MP Debray, E Mahdjoub, A Khalil

Homme de 67 ans

Décompensation acido-cétoïque de diabète
sur prostatite.





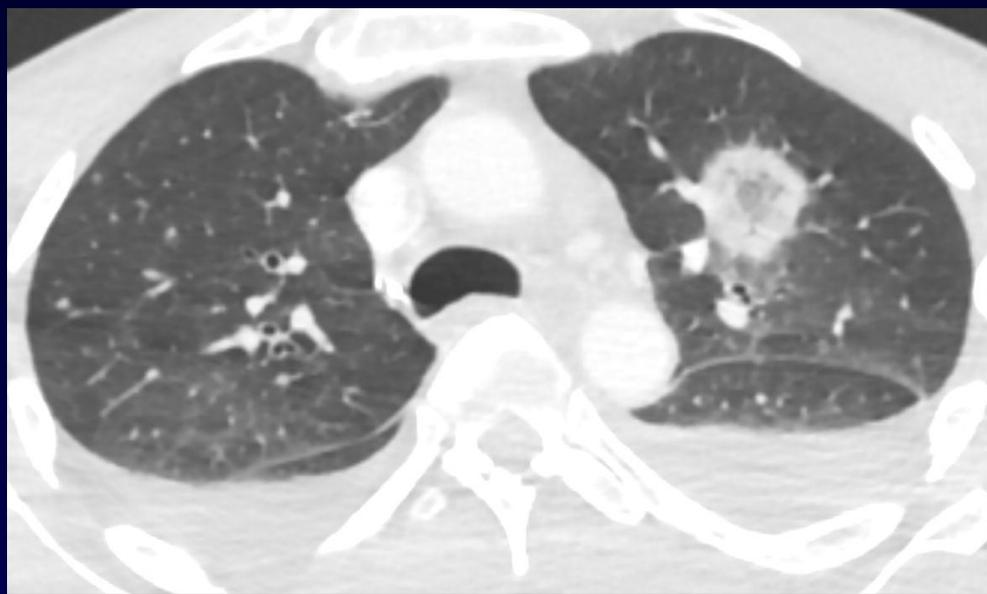

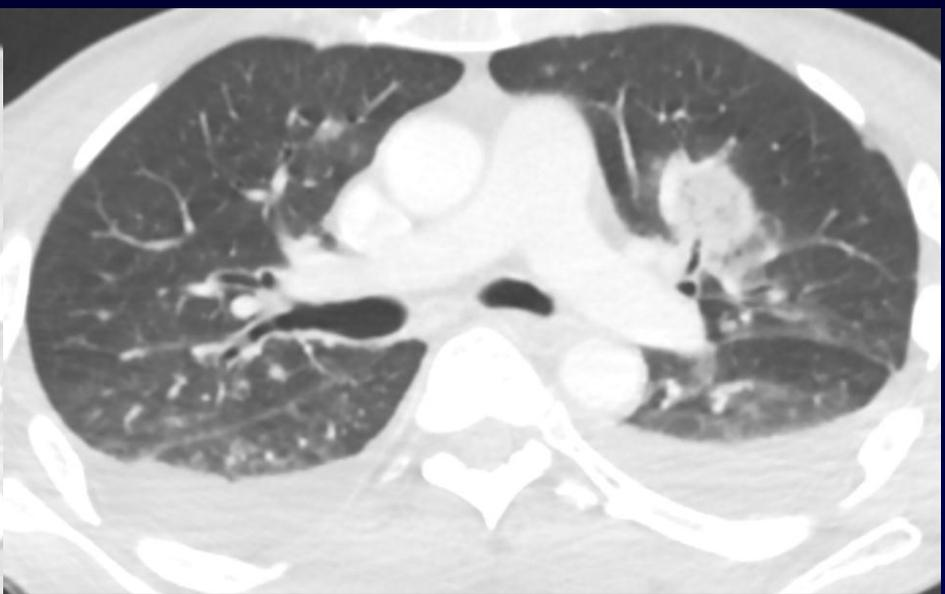

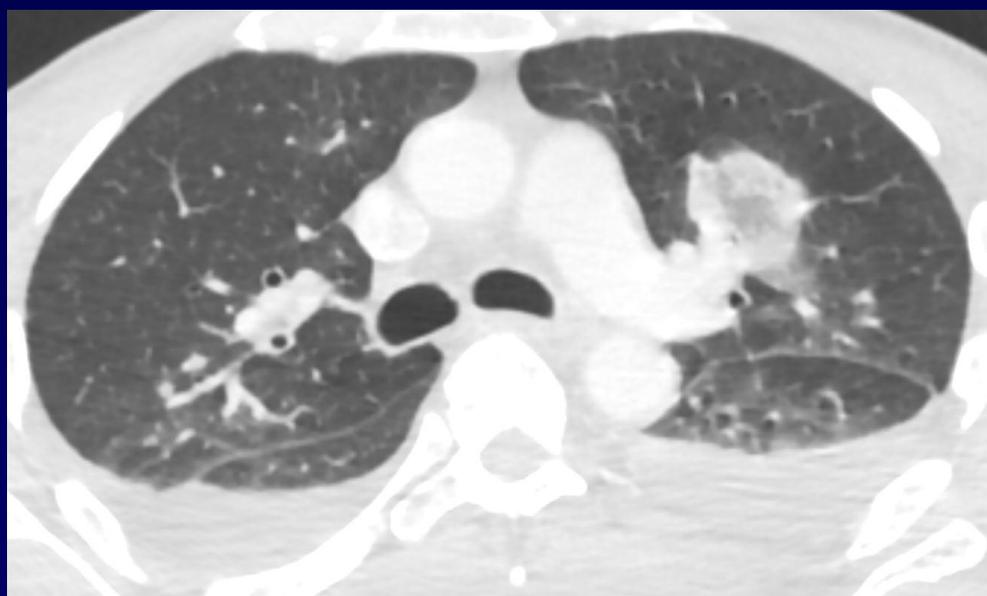

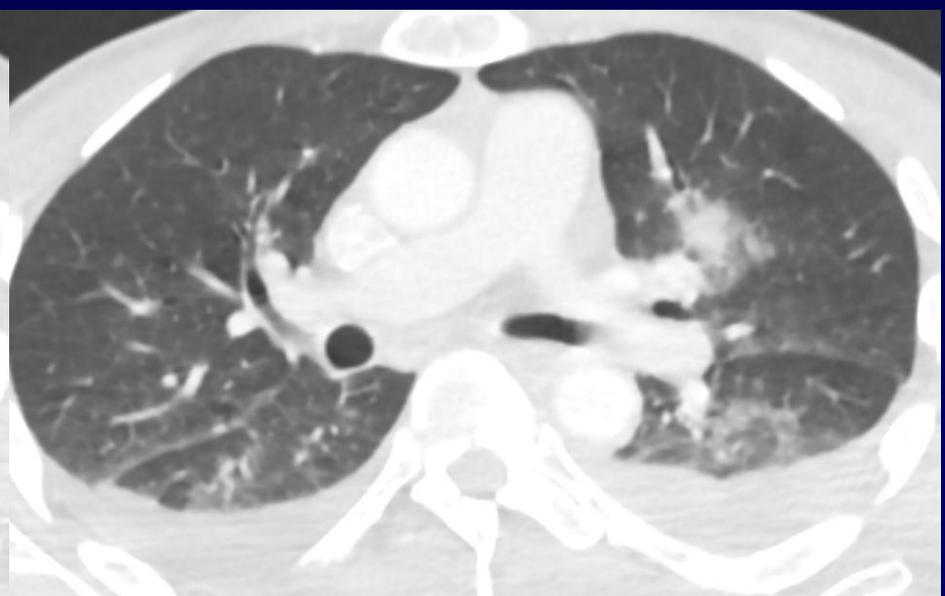

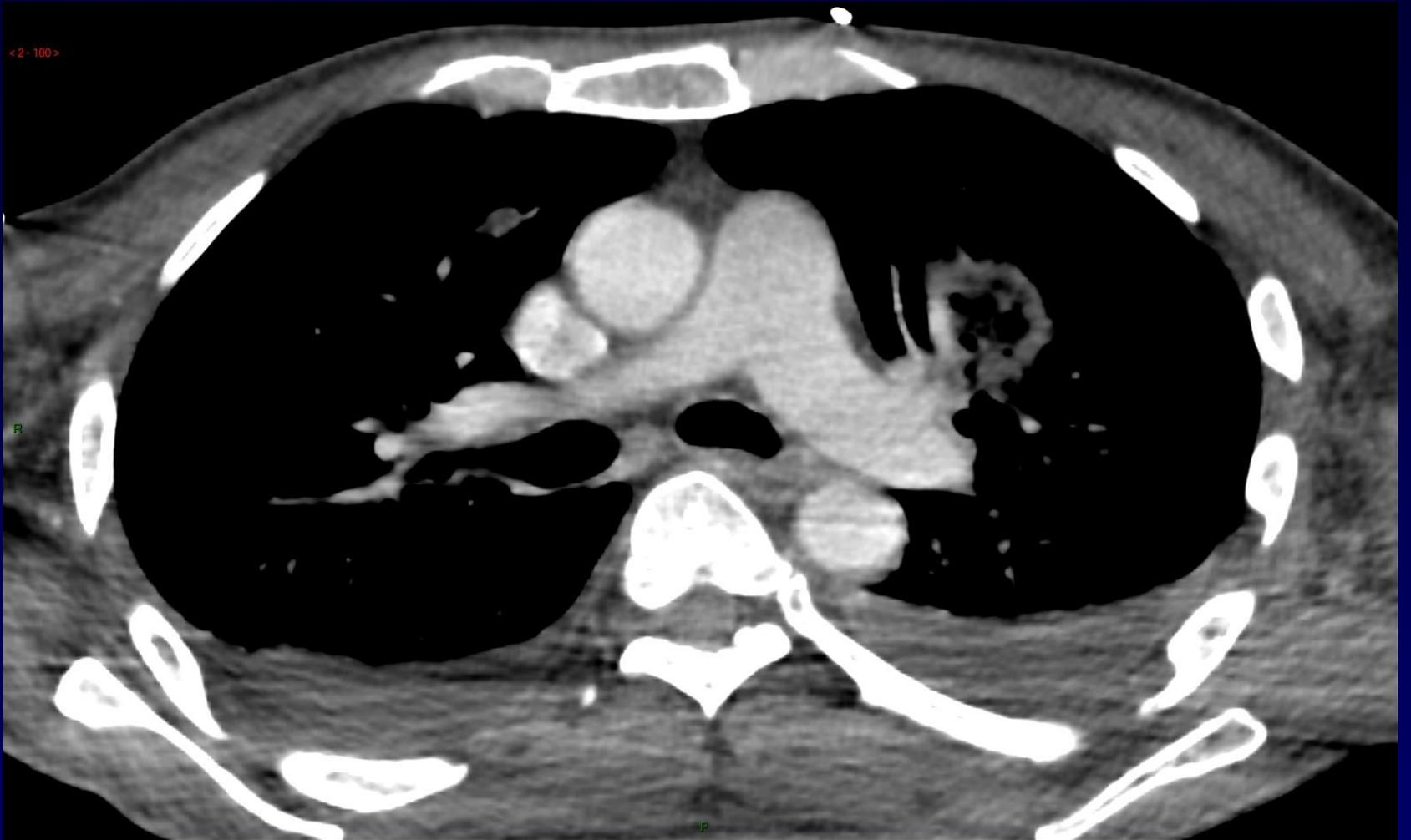

Fibroskopie bronchique

Obstruction et infiltration de la bronche segmentaire antérieure du culmen

Biopsies bronchiques

Inflammation +++, filaments mycéliens septés

Antigénémie aspergillaire +++++





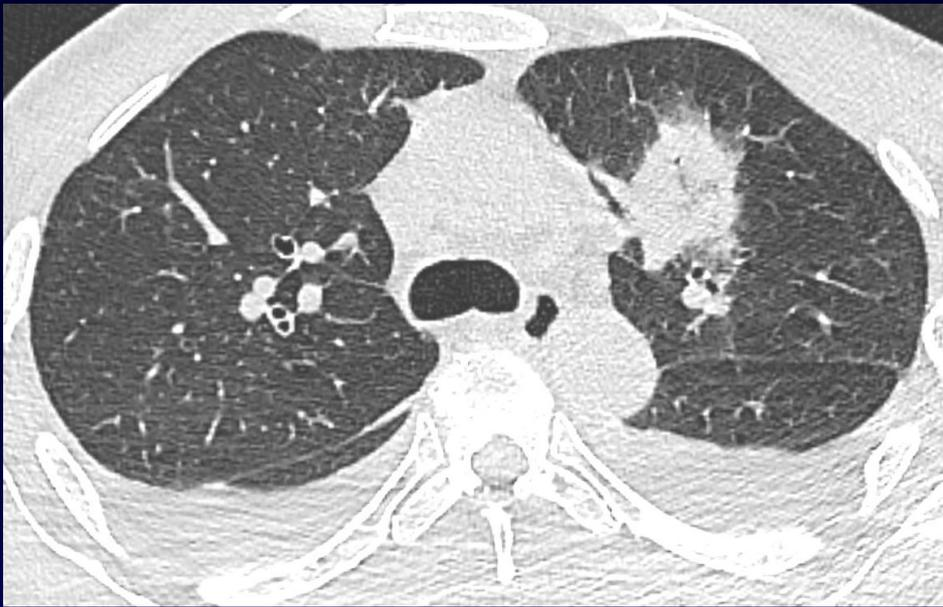

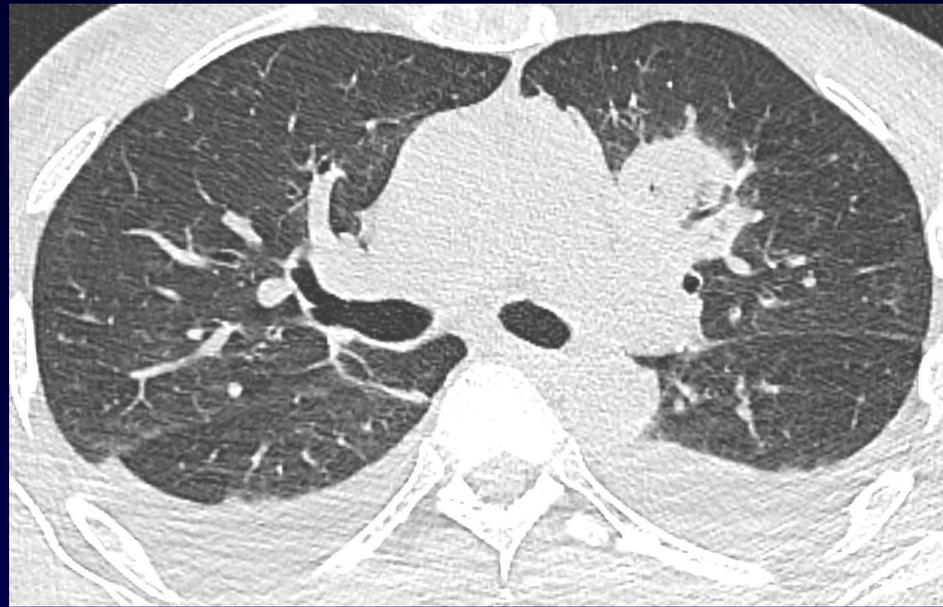

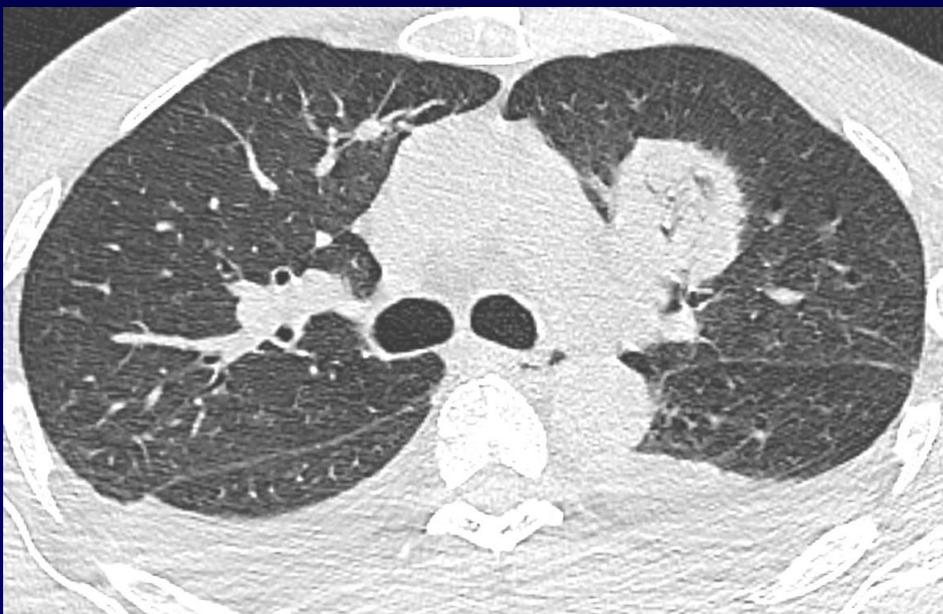

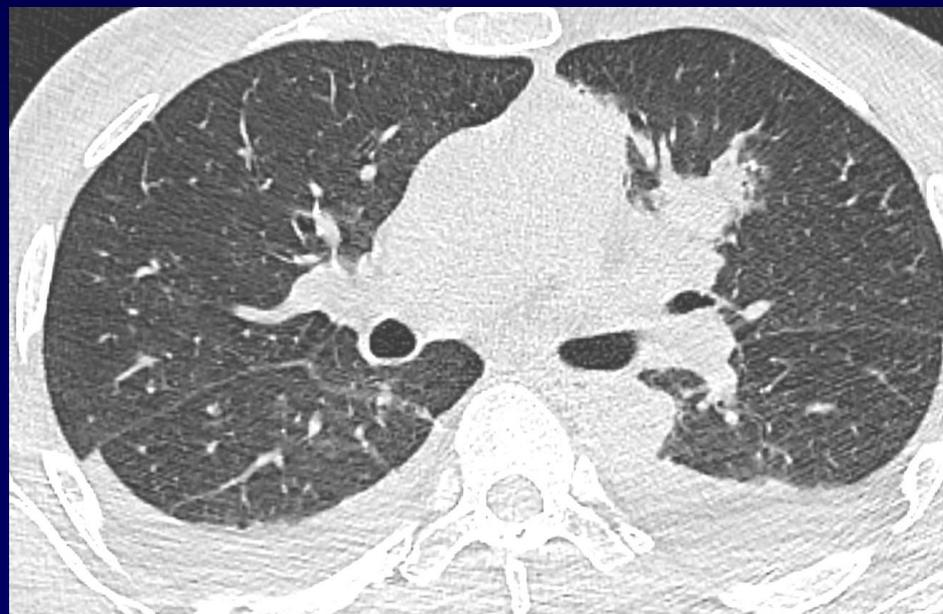

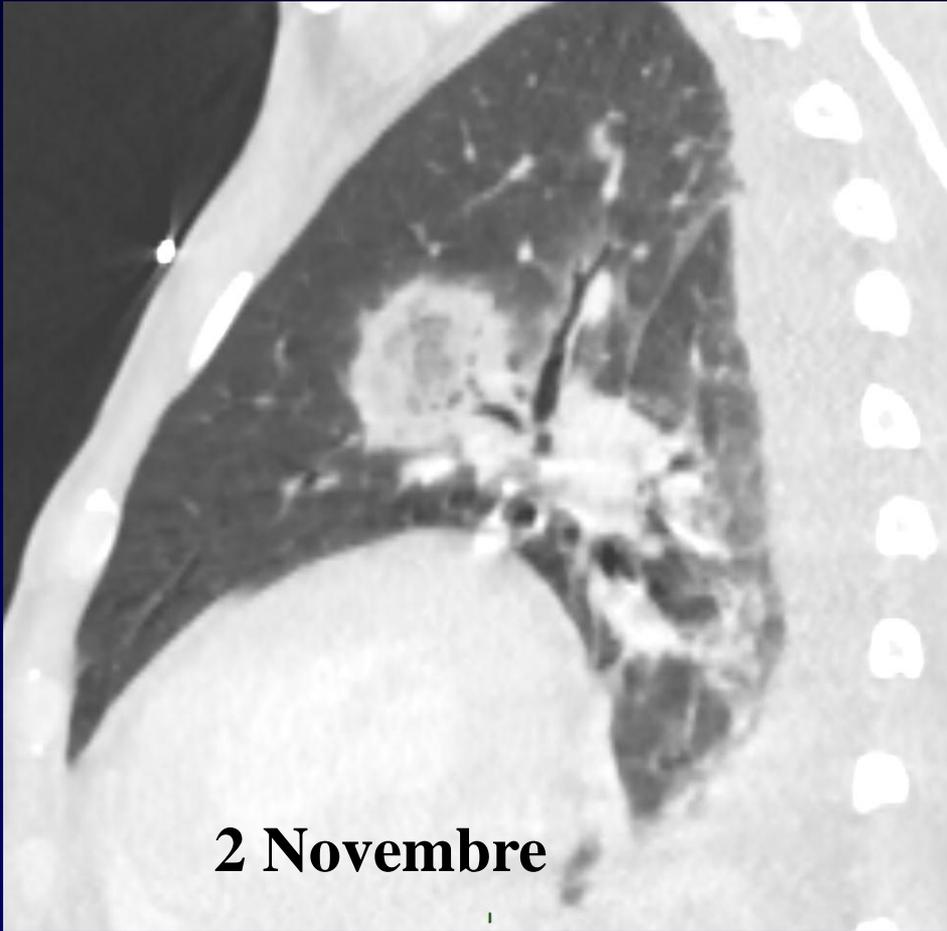

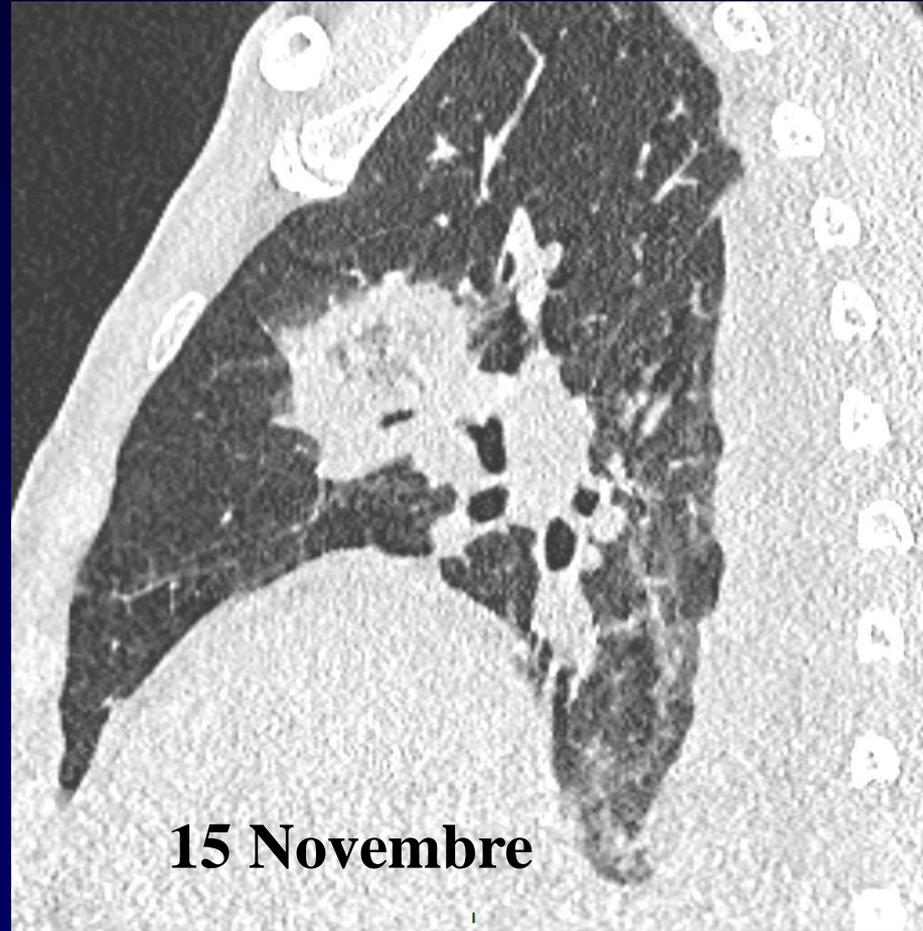

Diagnostic ?

Diagnostic

Aspergillose invasive

Traitement par Vfend